CASO 2

Rx mammografia

Donna 65 anni, asintomatica
Fam. negativa



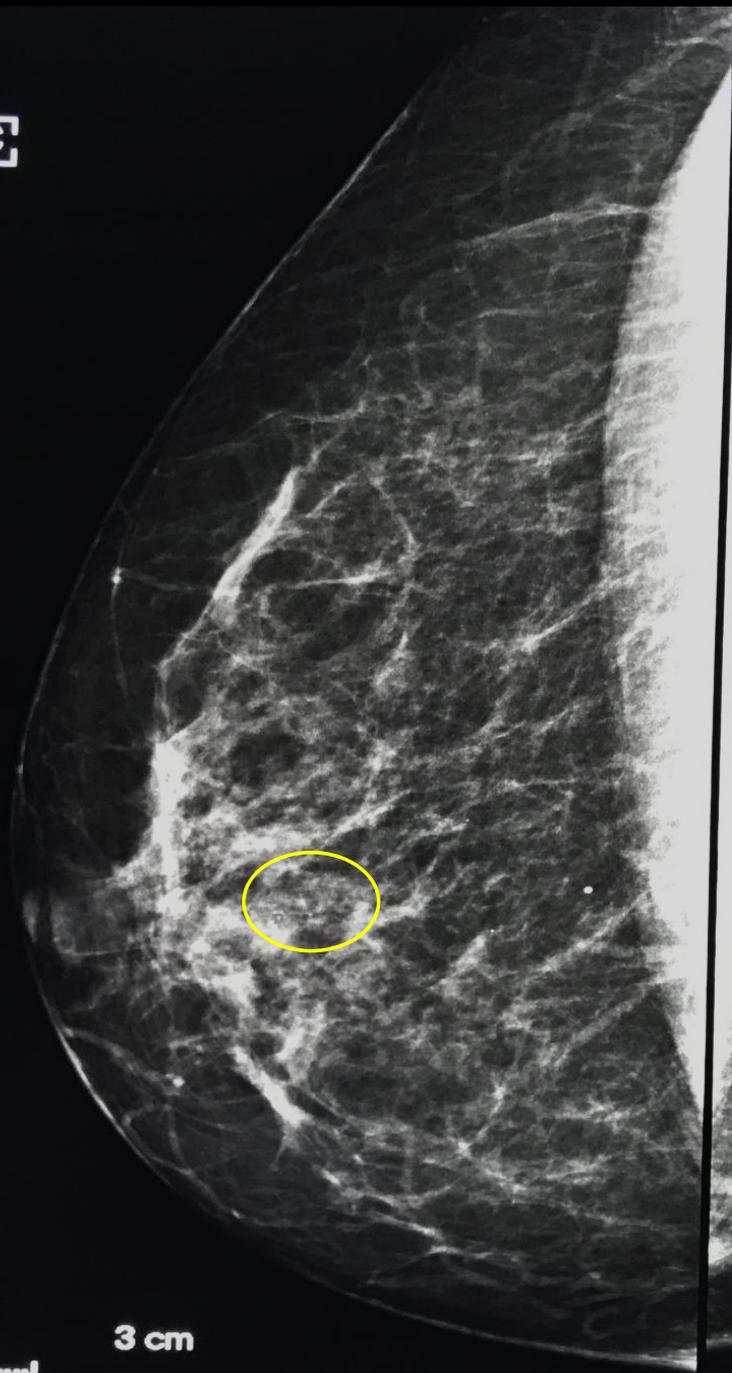

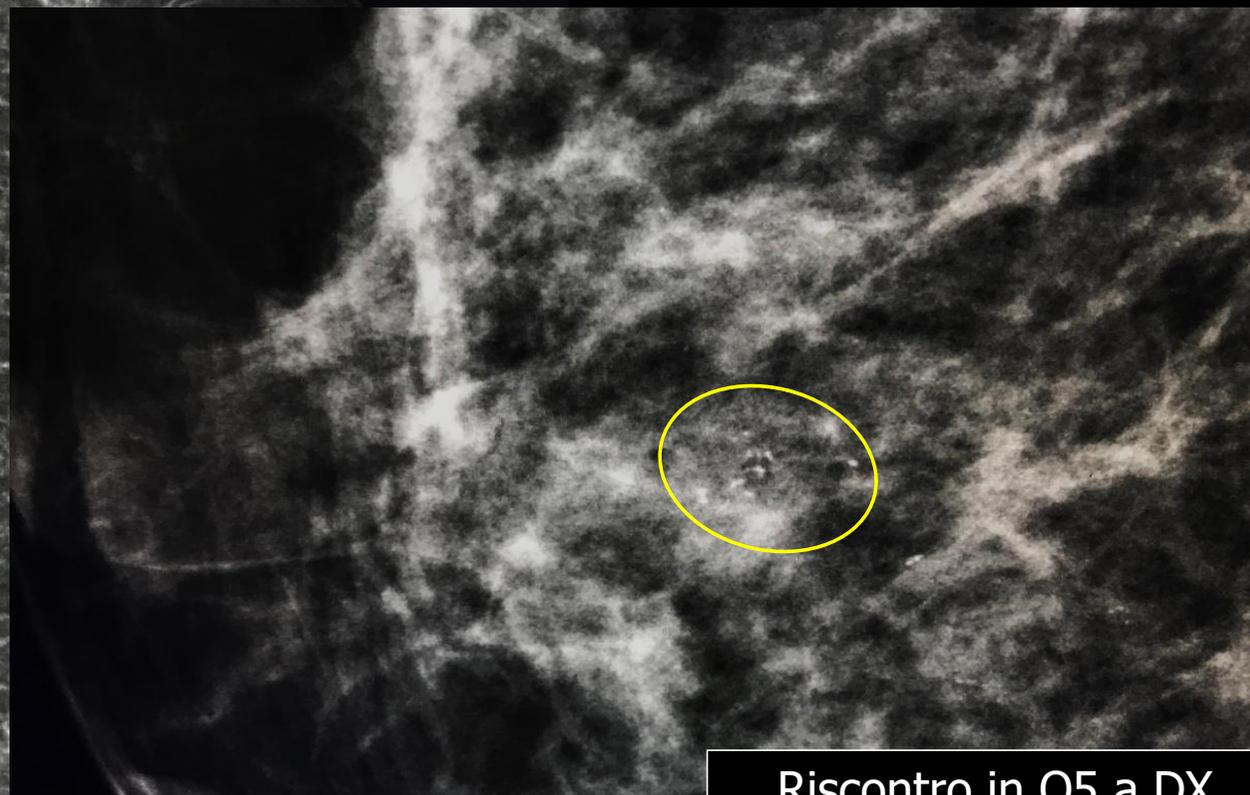

Riscontro in Q5 a DX
di un cluster di
Microcalcificazioni
(di 8 mm)

Rx mammografia

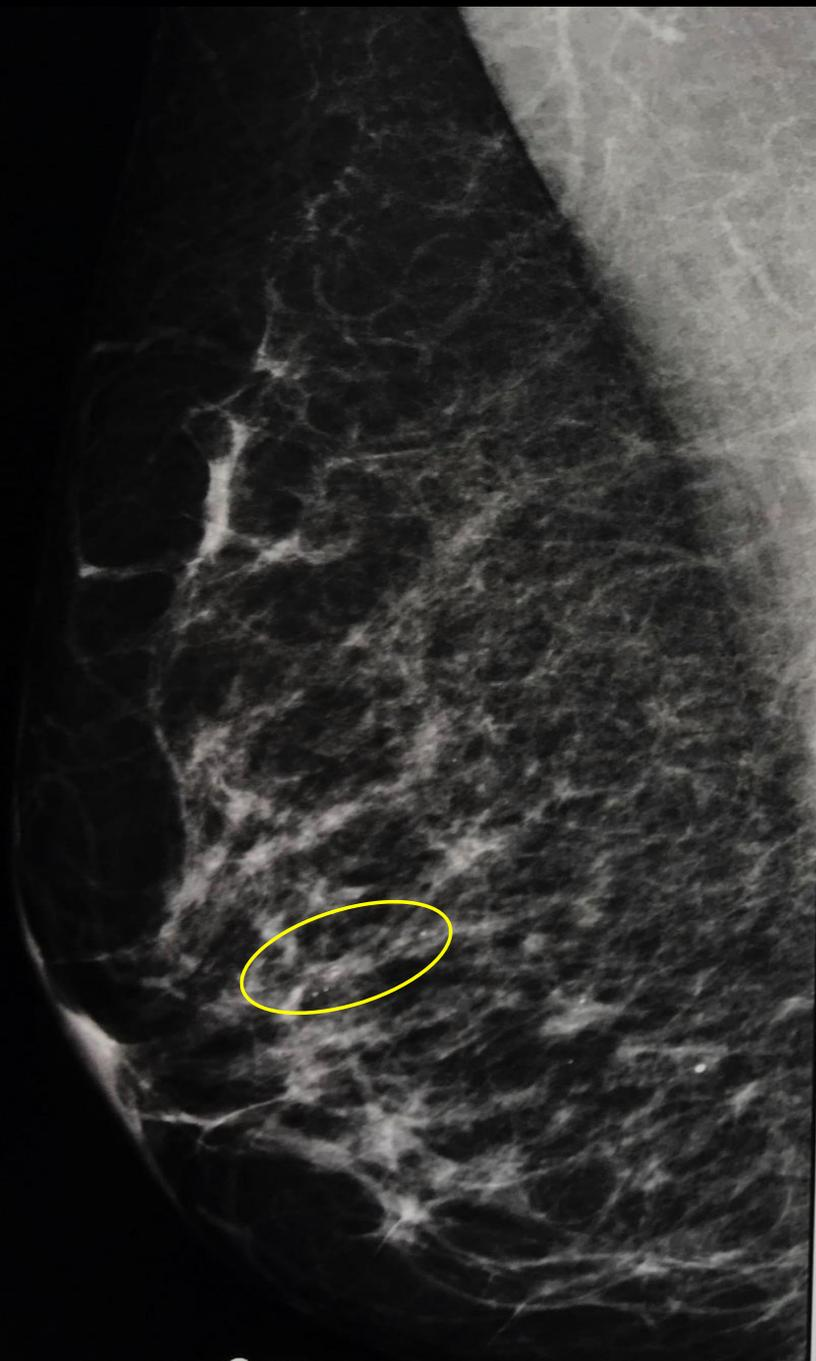

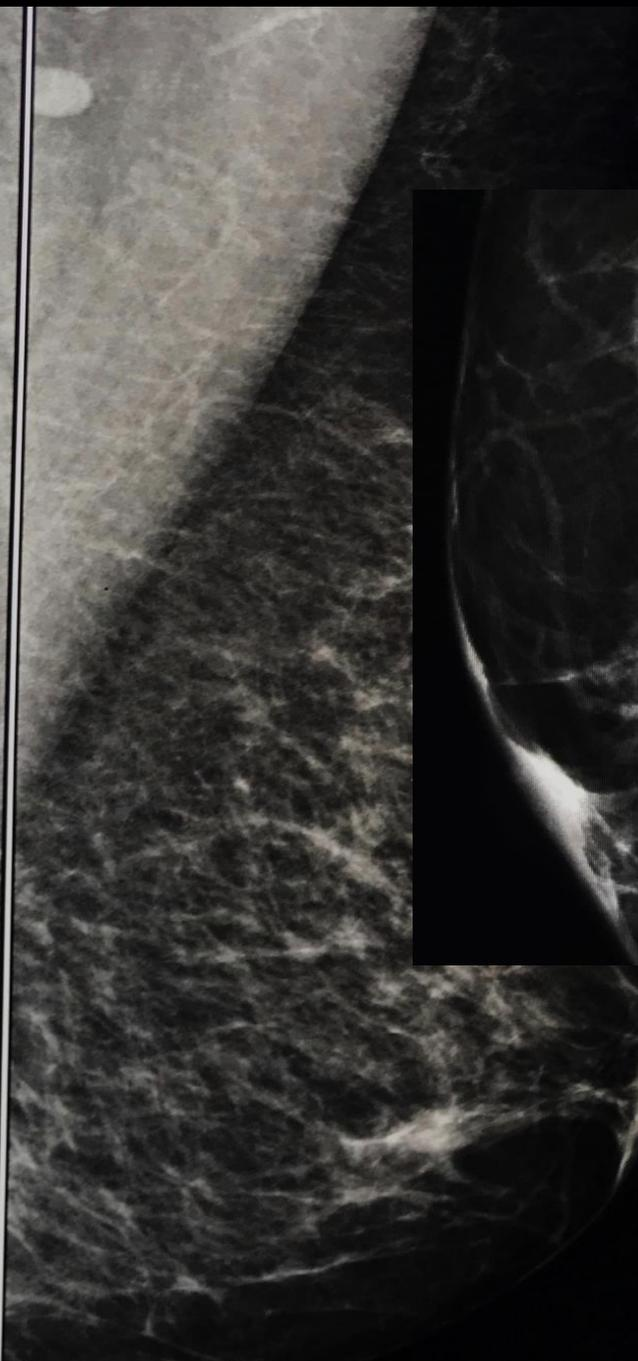

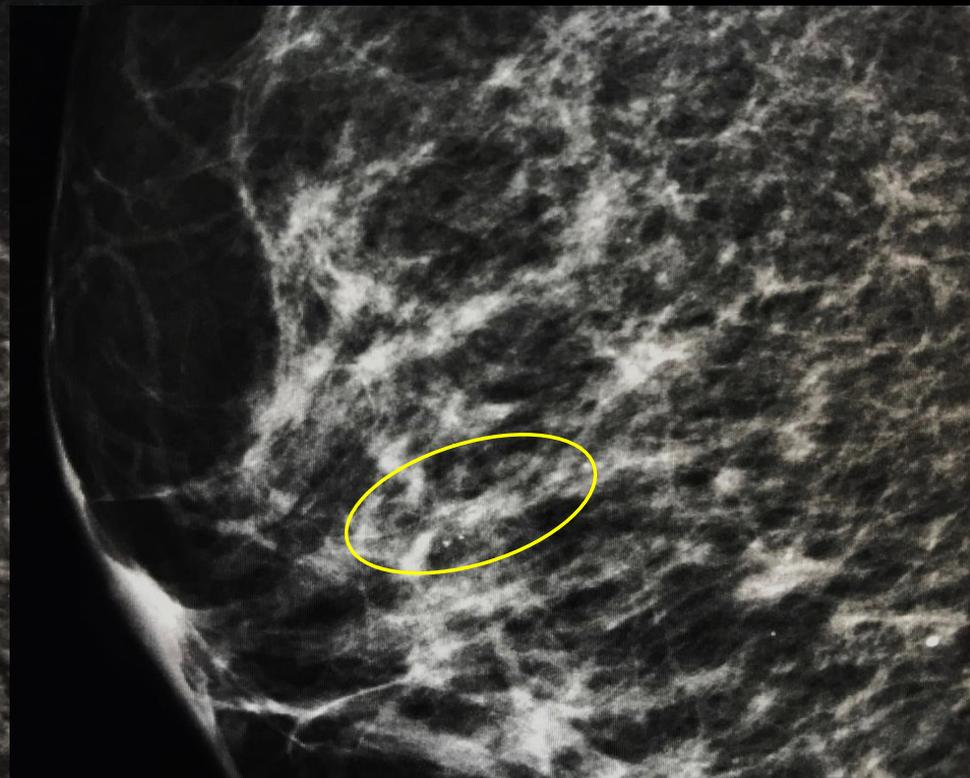

Mammografia 3D- Tomosintesi

Microcalcificazioni
Meglio visualizzabili
nelle immagini in Tomosintesi
(BIRADS R4)

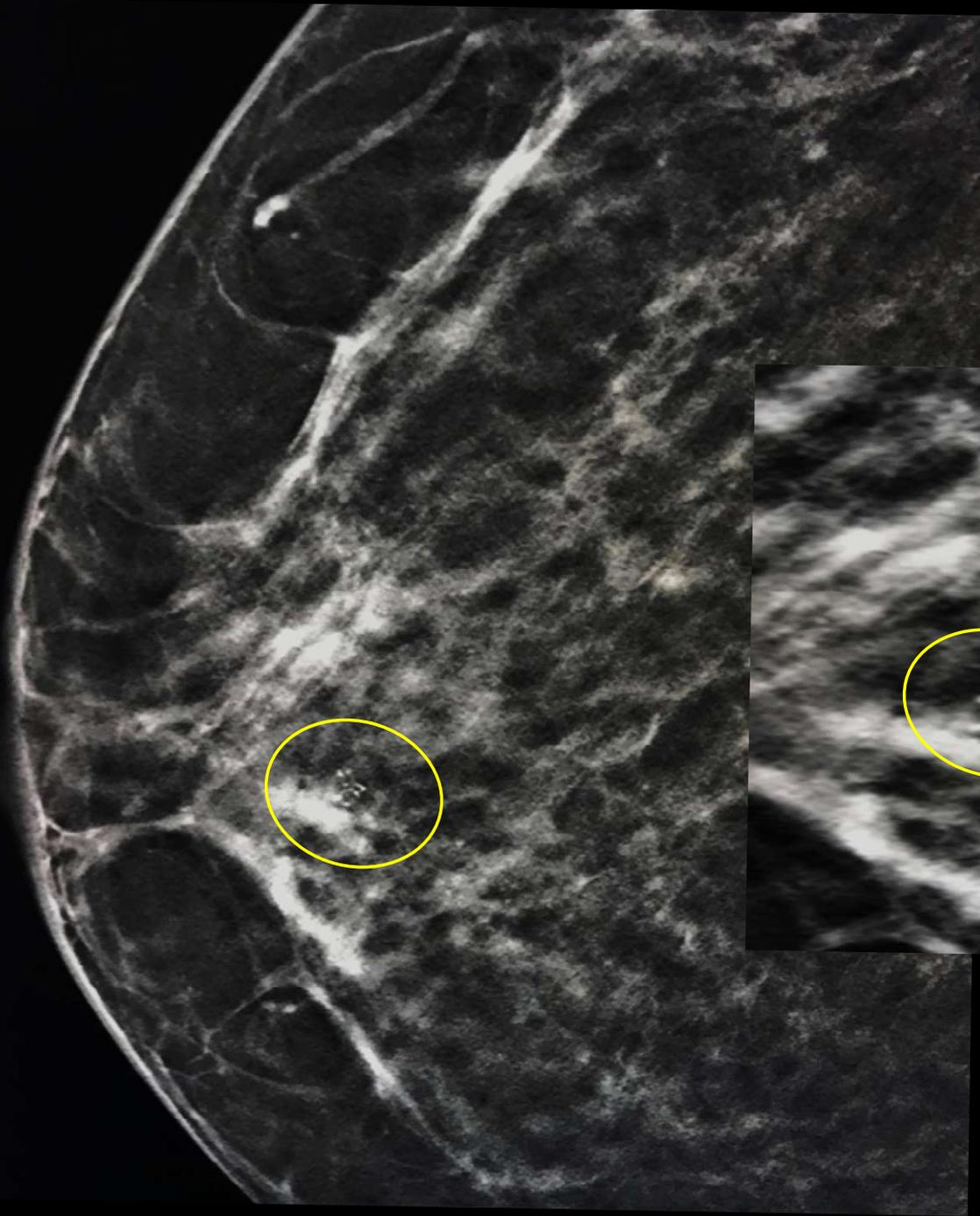

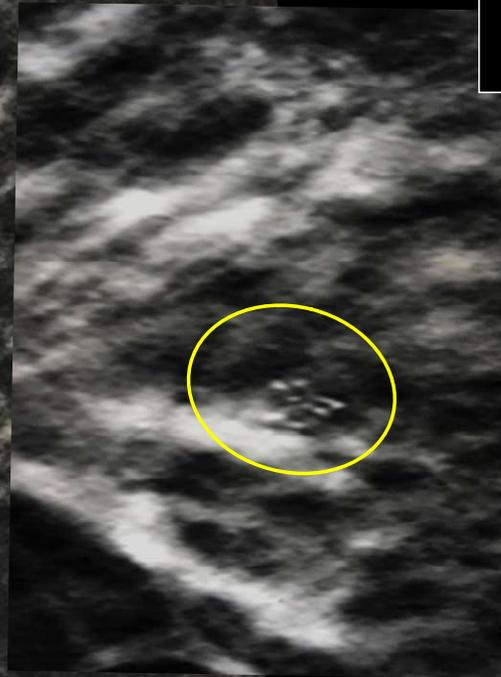

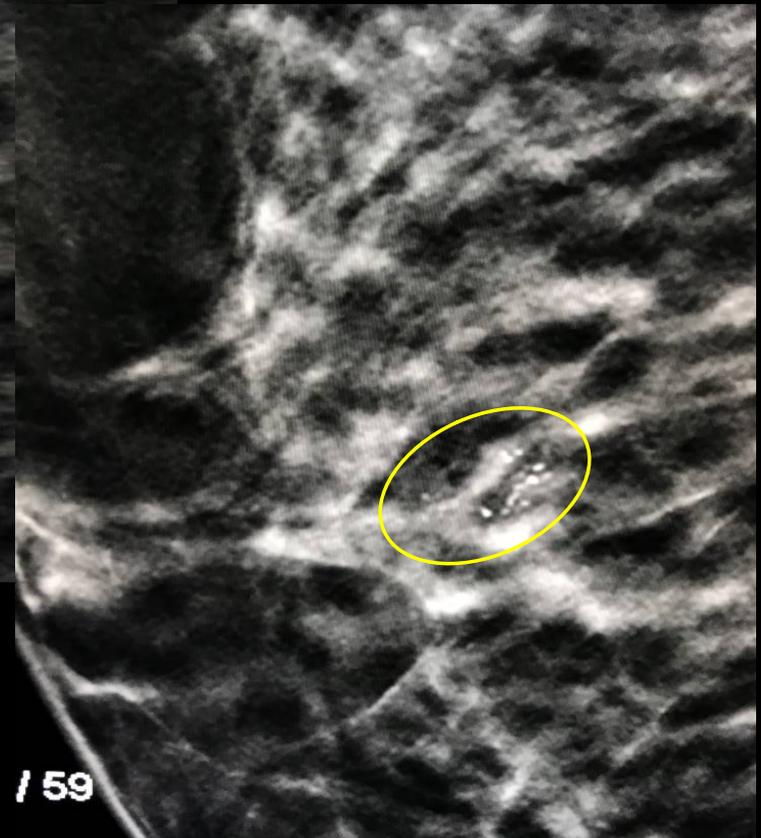

**Prelievo Agobiottico VABB con ago da 10 G
con guida Stereotassica
(su tavolo prono)**

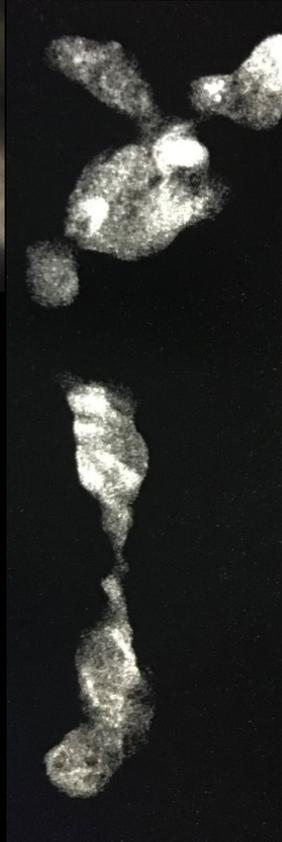

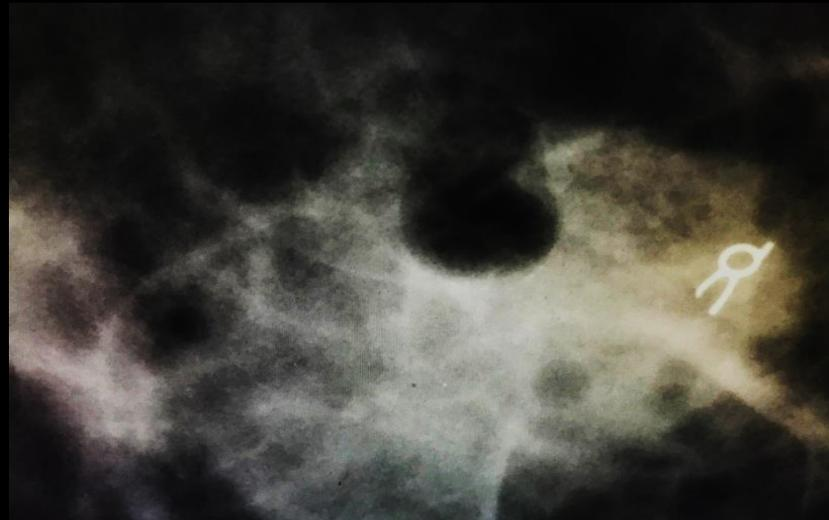

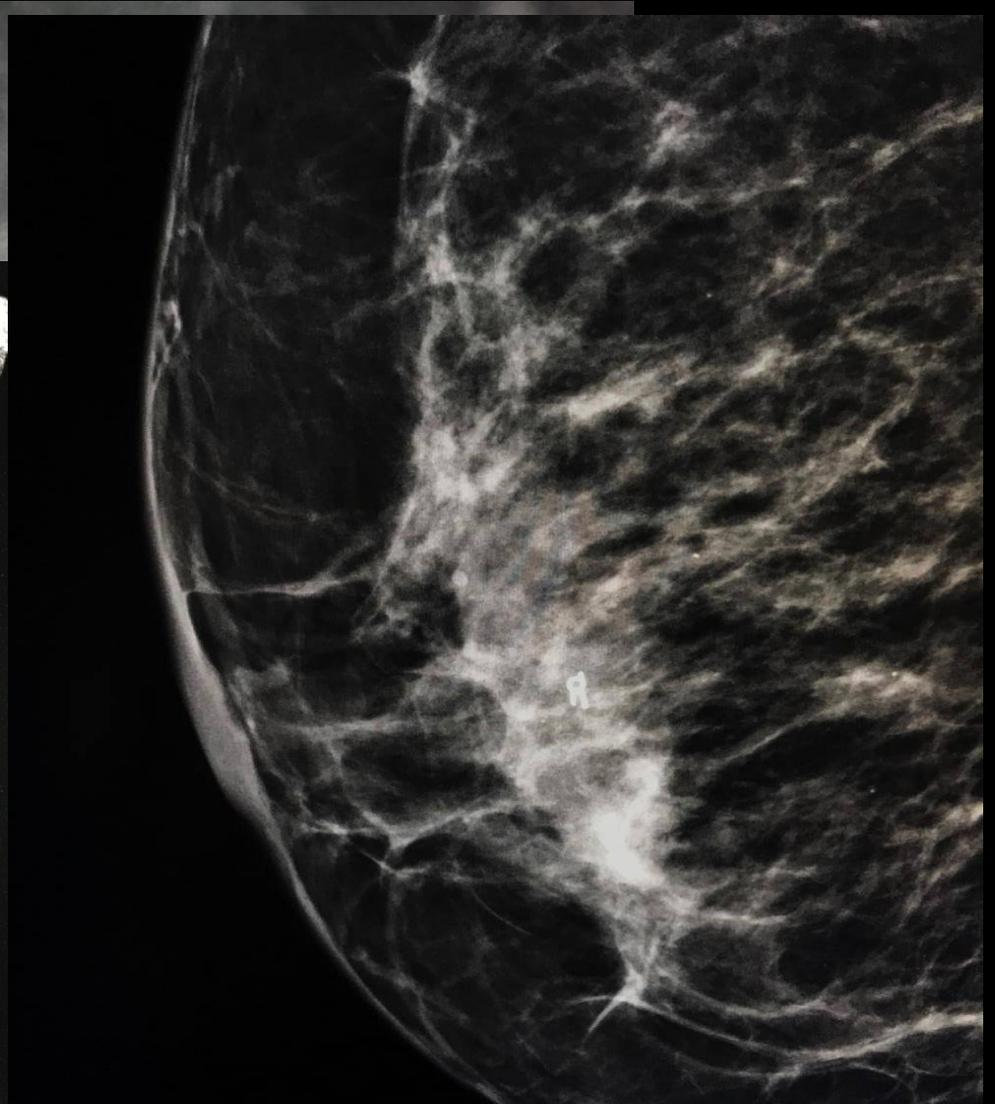

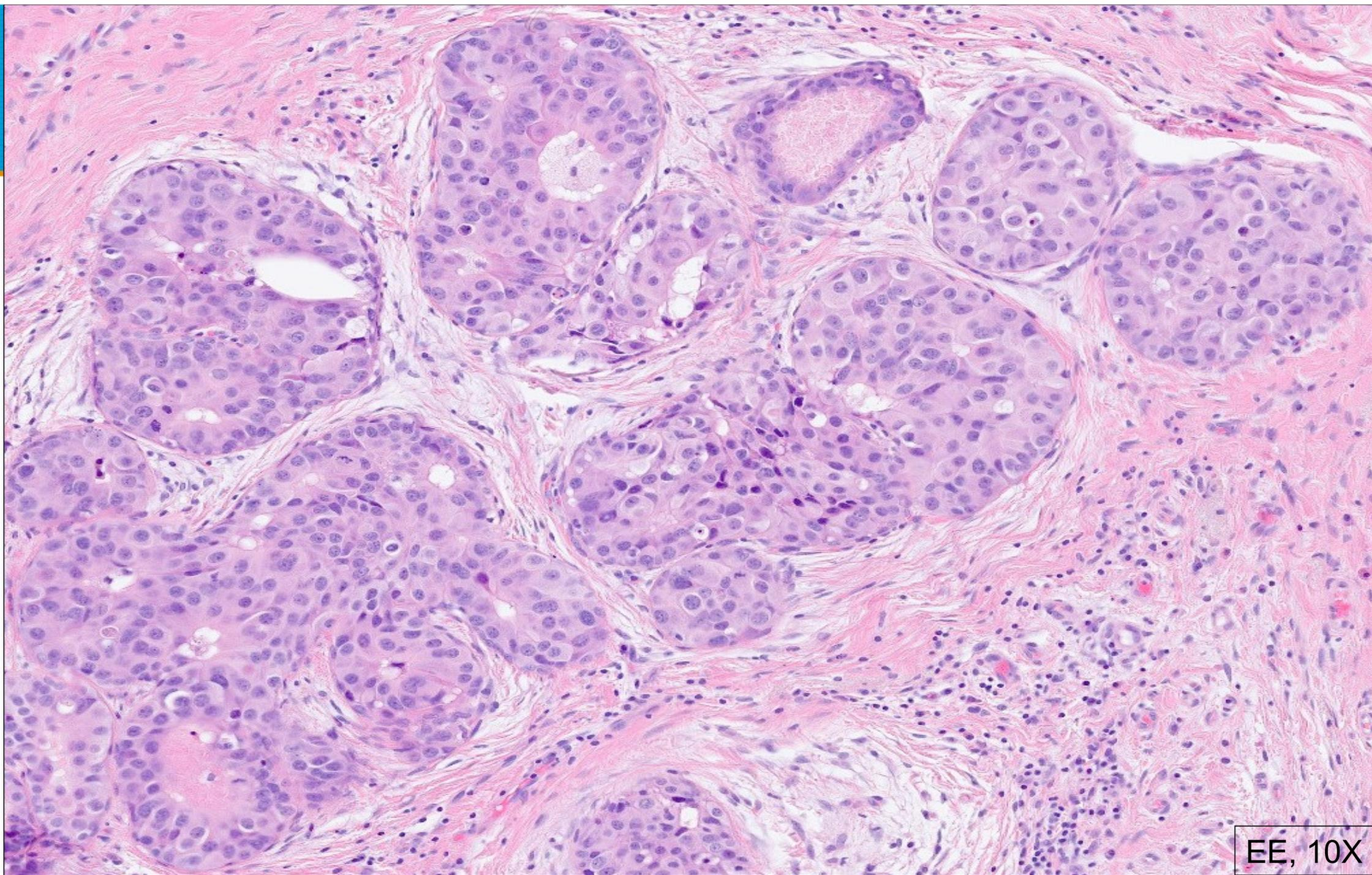

EE, 10X



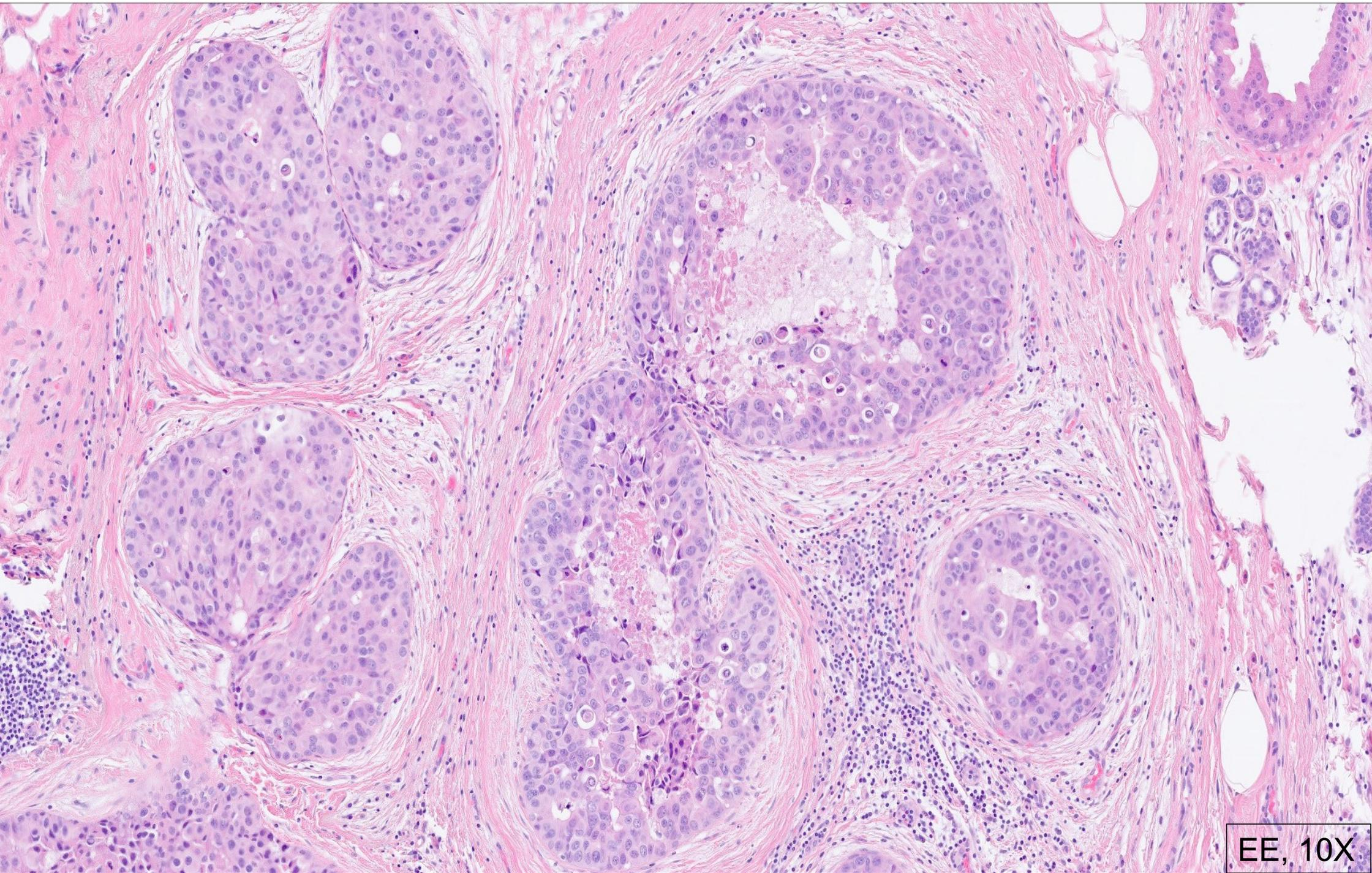

EE, 10X

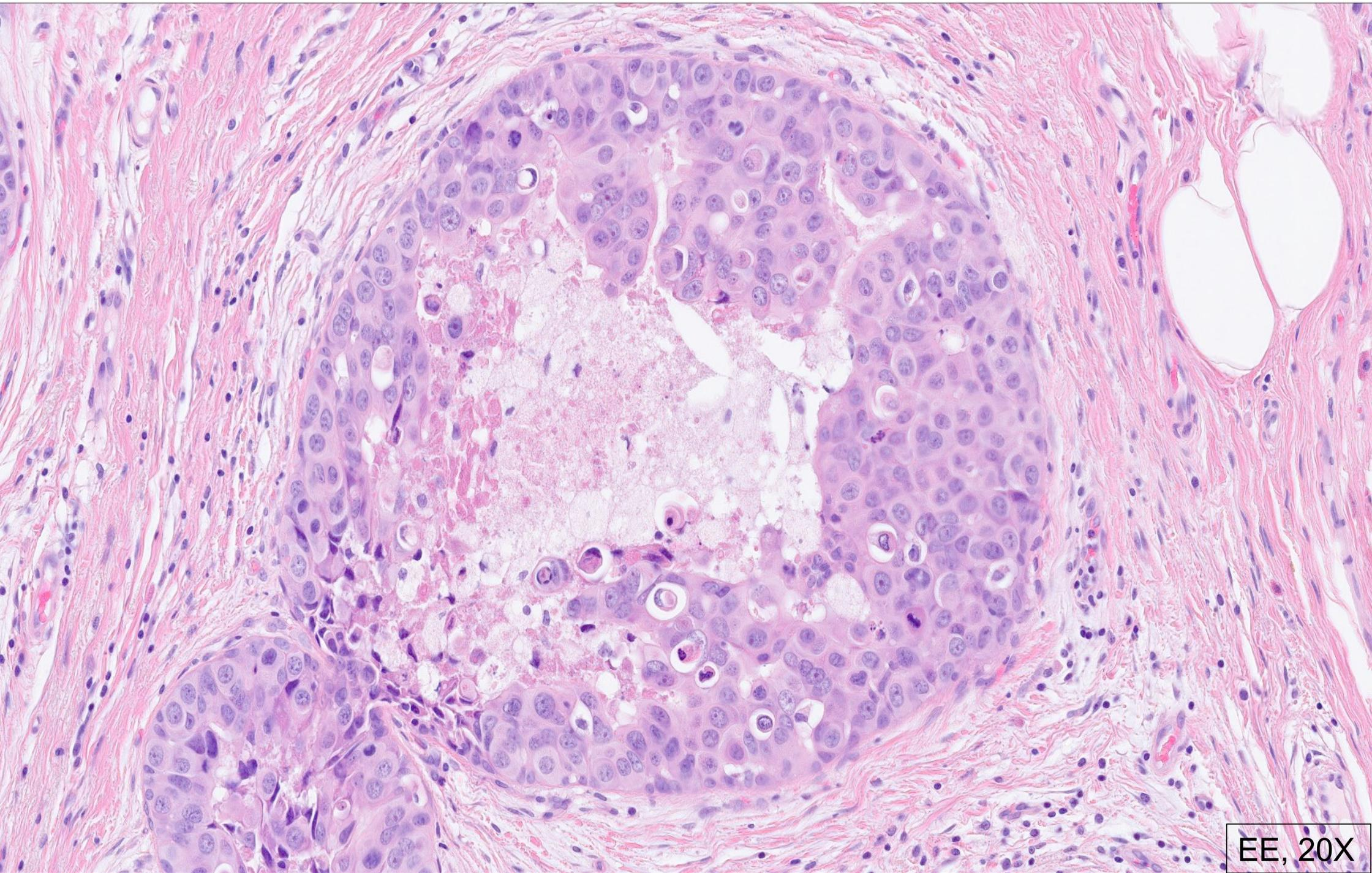

EE, 20X



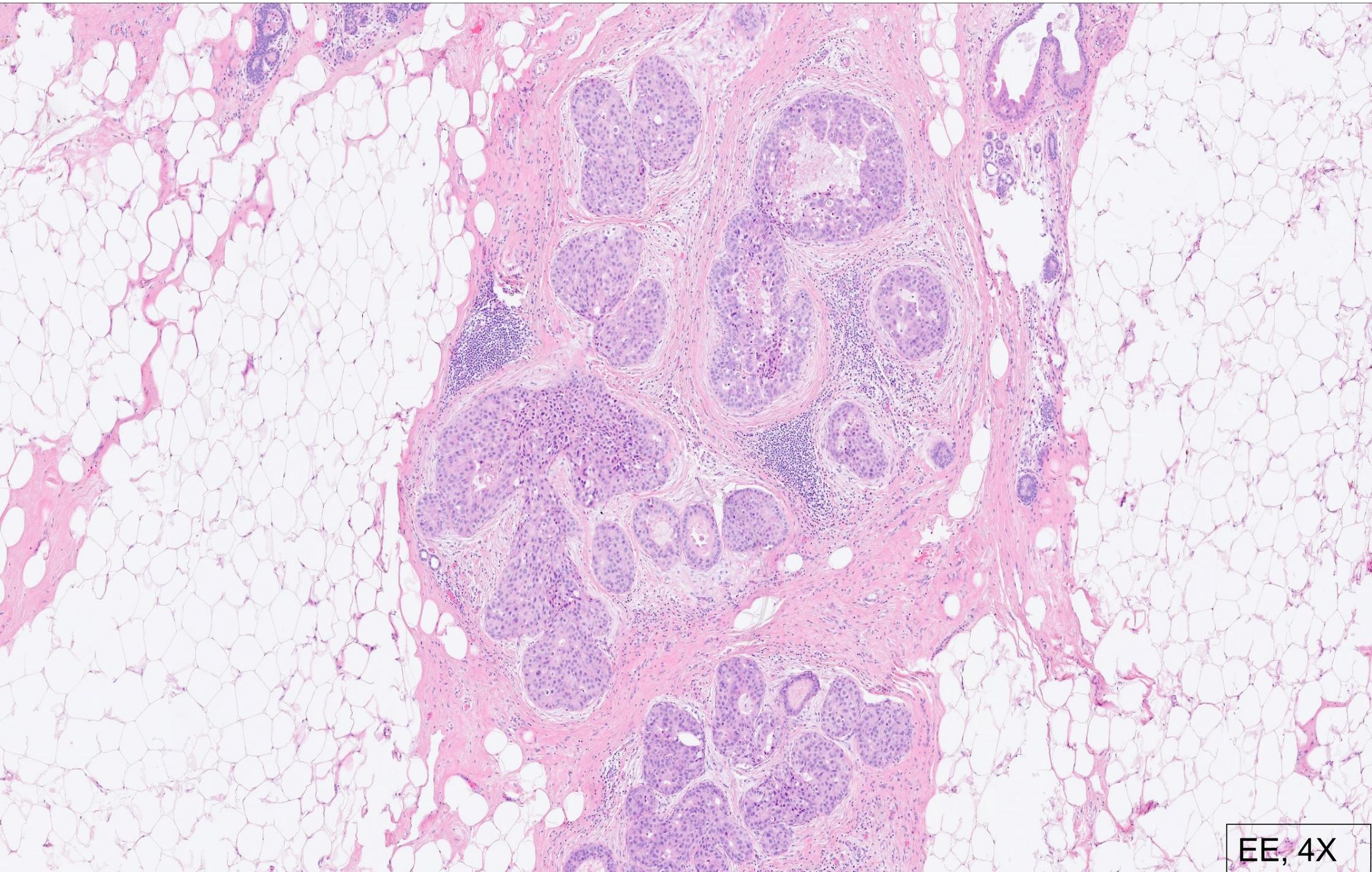

EE, 4X

Reperage Pre-chirurgico e Rx pezzo operatorio





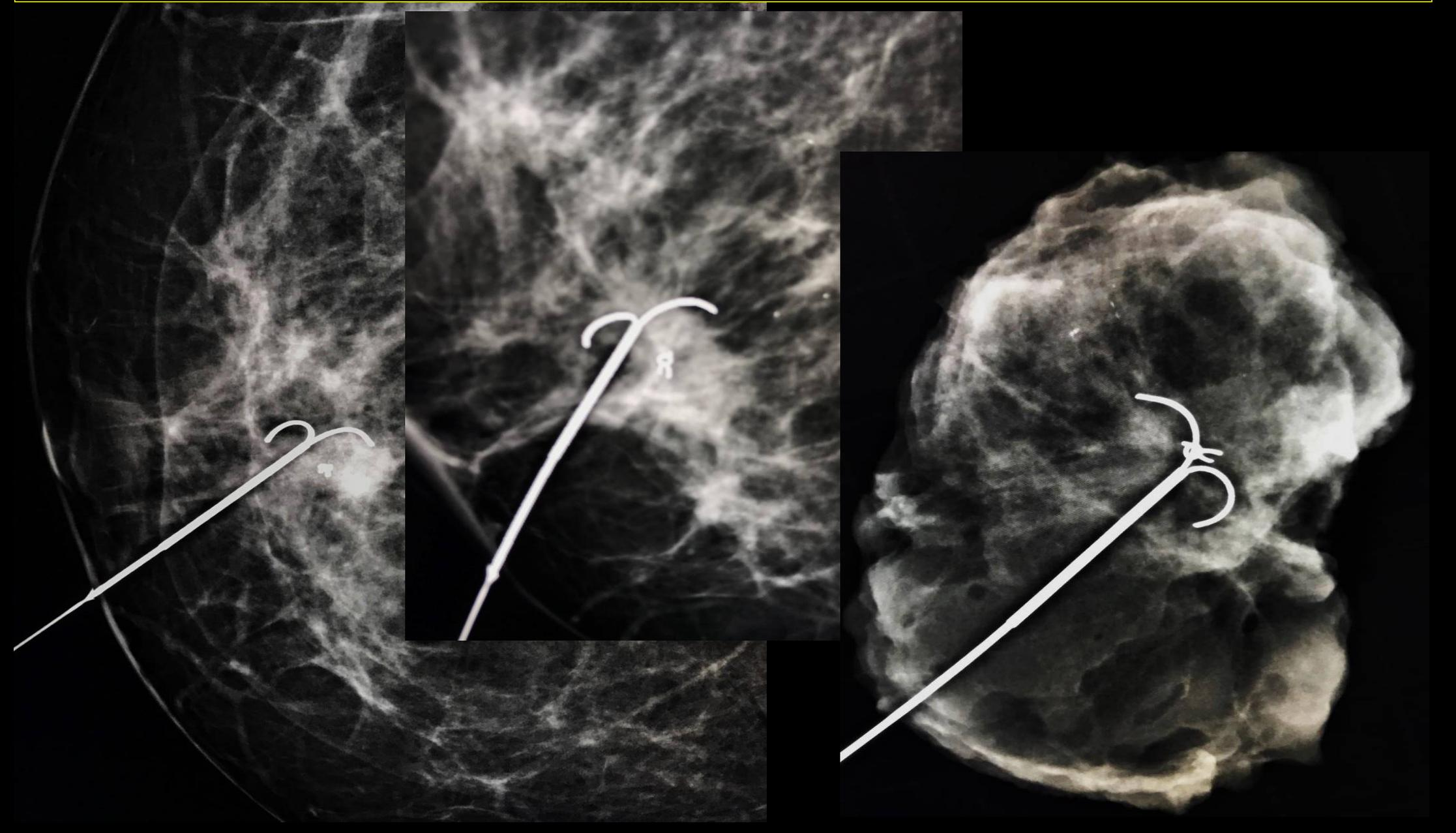

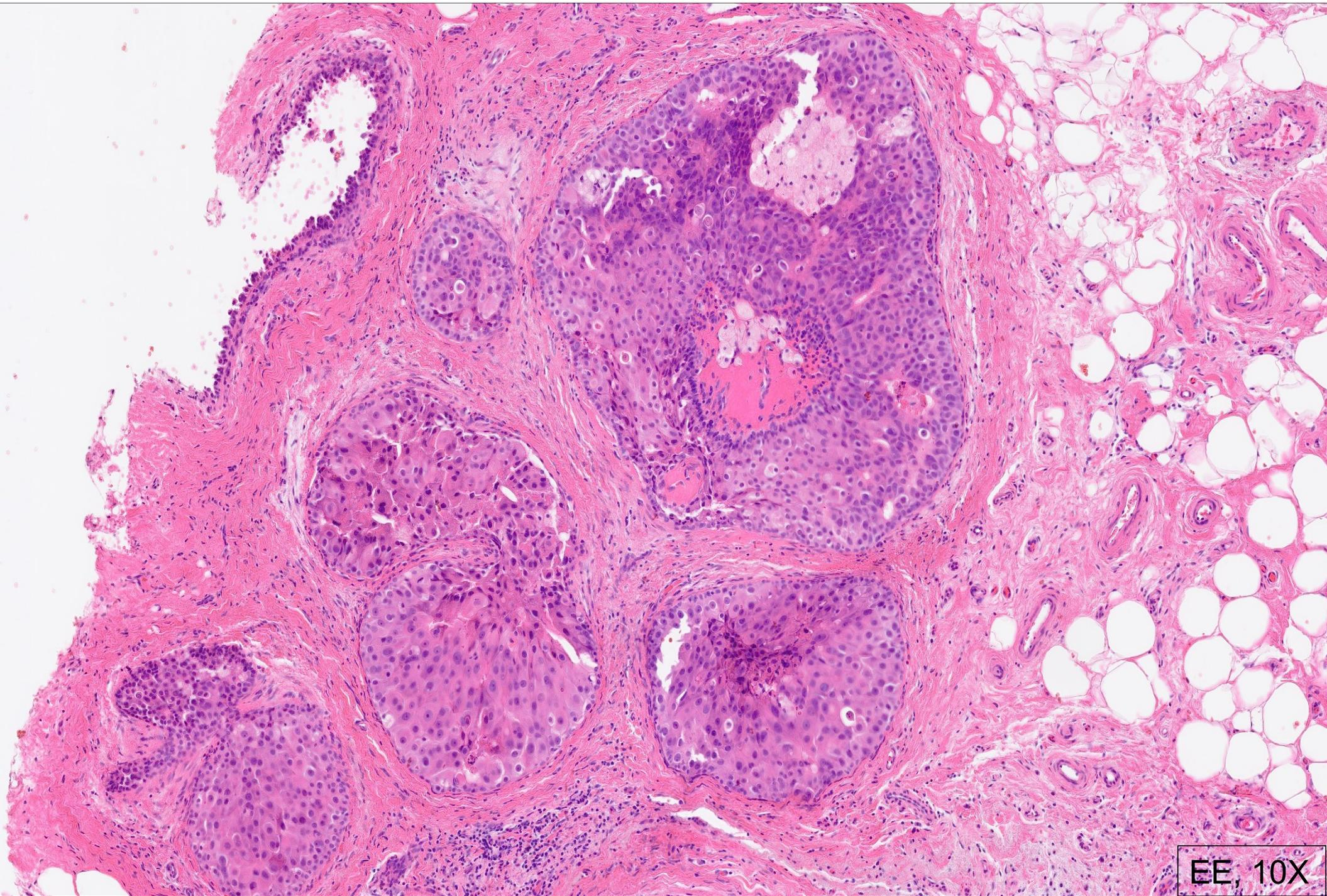

EE, 10X



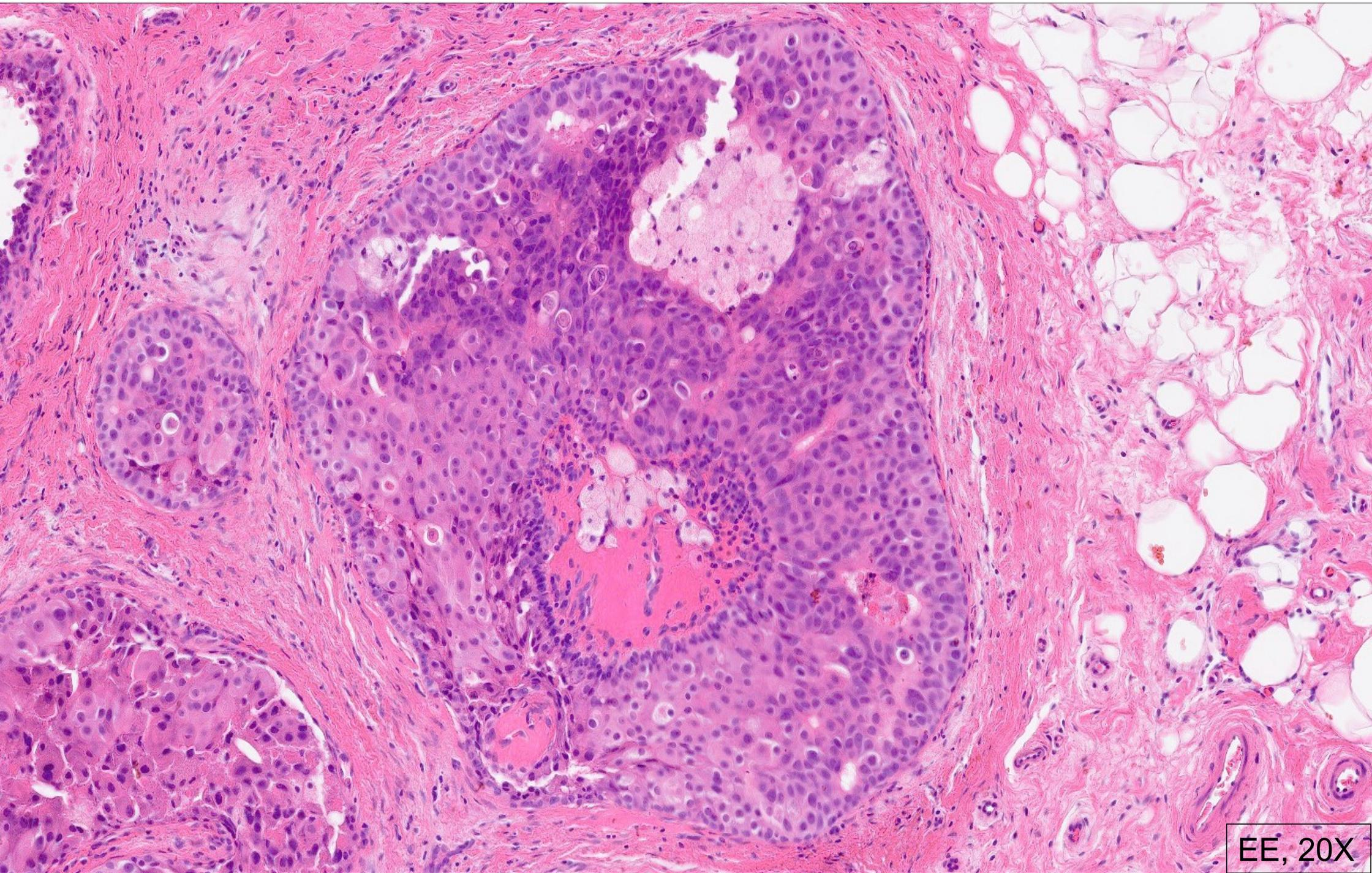

EE, 20X



GRAZIE PER L'ATTENZIONE